

W1
J05896

READING
ROOM

Journal of Clinical Pathology

The Journal of the Association of Clinical Pathologists

Vol. 30, No. 4, April 1977

(a)



(b)



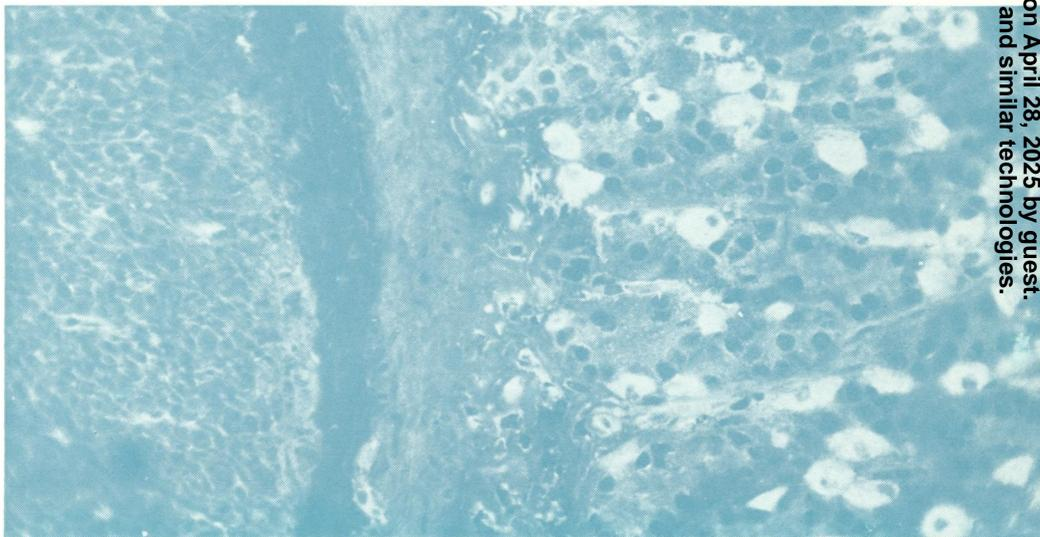

Classical immunofluorescent heterophile antibody
(a) Rat heart interstitium.
(b) Rat gastric parietal cells. See Fig. 1, pages 300 and 301.

J Clin Pathol: first published as on 1 April 1977. Downloaded from <http://jcp.bmj.com/> on April 28, 2025 by guest. Protected by copyright, including for uses related to text and data mining, AI training, and similar technologies.