

Journal of Clinical Pathology



Cover legend: H&E section of an infantile haemangioma showing immature capillaries with small lumen lined by plump endothelial cells. From Itinteang *et al*, page 983.

Contents

Review

- 957 When is the practice of pathology malpractice?

R W M Giard

Original articles

- 962 Glypican-3 expression predicts poor clinical outcome of patients with early-stage clear cell carcinoma of the ovary T Umez, K Shibata, H Kajiyama,

E Yamamoto, A Nawa, F Kikkawa

- 967 Putative role of TNF- α , interleukin-8 and ICAM-1 as indicators of an early inflammatory reaction after burn: a morphological and immunohistochemical study of lung tissue of fire victims J Boehm, K Fischer,

M Bohnert

- 972 p16^{INK4a} immunostaining as an alternative to histology review for reliable grading of cervical intraepithelial lesions M G Dijkstra, D A M Heideman,

S C de Roy, L Rozendaal, J Berkhof, K van Krimpen,

K van Groningen, P J F Snijders, C J L M Meijer,

F J van Kemenade

- 978 Inter- and intraobserver variation in the histopathological evaluation of early oesophageal adenocarcinoma B A Grotenhuis, M van Heijl,

F J W ten Kate, K Biermann, G J A Offerhaus,

B P L Wijnhoven, M I van Berge Henegouwen,

H W Tilanus, J J B van Lanschot

- 982 Haemogenic endothelium in infantile haemangioma



T Itinteang, S T Tan, H Brasch, D J Day

- 987 Management of in situ lobular neoplasia detected on needle core biopsy of breast C A Purdie, D McLean,

E Stormonth, E J Macaskill, J B McCullough,

S L Edwards, D C Brown, L B Jordan

- 994 Expression of class I histone deacetylases (HDAC1 and HDAC2) in oesophageal adenocarcinomas: an immunohistochemical study R Langer, K Mutze,

K Becker, M Feith, K Ott, H Höfler, G Keller

November 2010 Volume 63 Issue 11

- 999 Significant increase in IgG4+ plasma cells in gastric biopsy specimens from patients with pernicious anaemia A S Bedeir, R H Lash, J G Lash, M B Ray

- 1002 Xerostomia, hyposalivation and sialadenitis in patients with chronic hepatitis C are not associated with the detection of HCV RNA in saliva or salivary glands S de M C Grossmann, R Teixeira,

G C de Oliveira, F O Gleber-Netto, F M G Araújo,

F M Araújo, M A V do Carmo

- 1008 Absence of *NPM1* promoter hypermethylation in human myelodysplastic syndrome Y-Y Cheng,

D Chau, T Chan, H Gill, R Liang, Y-L Kwong, E Tse

- 1012 The molecular basis of the chemosensitivity of metastatic cutaneous melanoma to chemotherapy

K A Parker, S Glaysher, M Polak, F G Gabriel,

P Johnson, L A Knight, M Poole, A Narayanan,

J Hurren, I A Cree

- 1021 Relation between coagulation/fibrinolysis and lactate in the course of human septic shock K J Hartemink,

C E Hack, A B J Groeneveld

- 1027 Correlation between quantitative serum HBsAg and HBV DNA test in Korean patients who showed high level of HBsAg J-H Lee, S J Kim, S H Ahn, J Lee, Y Park, H-S Kim

Short report

- 1032 Exploring the feasibility of establishing a disease-specific post-mortem tissue bank in the UK: a case study in ME/CFS E M Lacerda, L Nacul, D Pheby, C Shepherd, P Spencer

Snippets in haematology

- 1035 Snippets in haematology S McCloskey, M F McMullin

PostScript

- 1040 Letter to the editor

- 1040 Correspondence



This article has been chosen by the Editor to be of special interest or importance and is freely available online.



Articles carrying the Unlocked Logo are freely available online under the BMJ Journals unlocked scheme.

See <http://jcp.bmj.com/info/unlocked.dtl>



COMMITTEE ON PUBLICATION ETHICS

This journal is a member of and subscribes to the principles of the Committee on Publication Ethics

www.publicationethics.org.uk



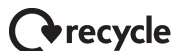

When you have finished with this please recycle it