

Supplemental file Tabasaran et al. PAX6 in ependymoma.

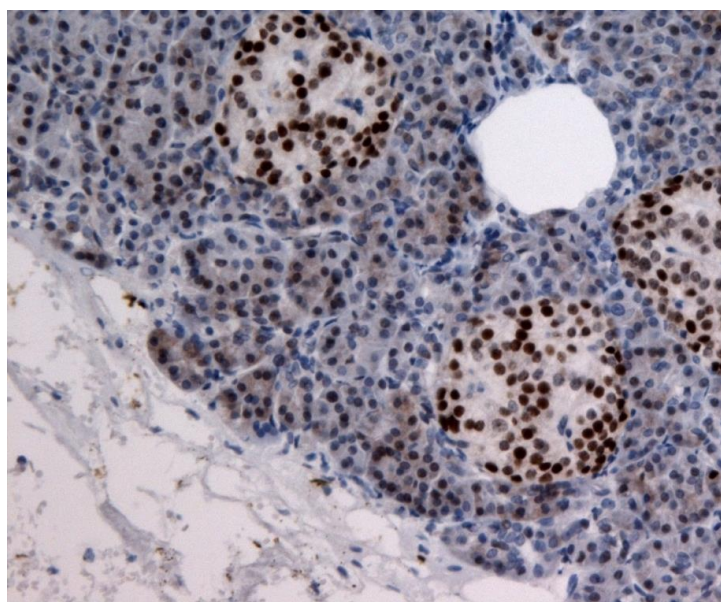

Figure 1: Immunohistochemistry PAX6: Positive control: nuclear staining of pancreatic islets (brown).

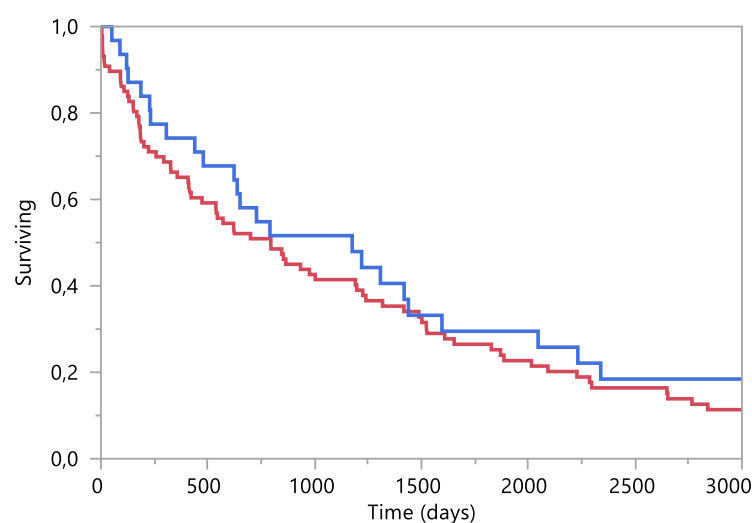

Figure 2A: Kaplan-Meier analysis for Ependymomas separated by histological grade (red: WHO grade II, n=87; blue: WHO grade III, n=32 (Log-rang: p=0.2399).

2

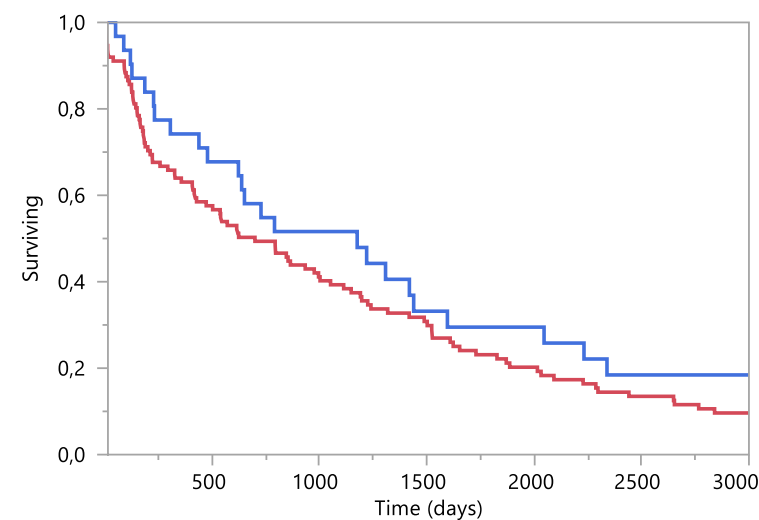

Figure 2B: Kaplan-Meier analysis for Ependymomas separated by histological grade including myxopapillary ependymomas as grade II tumors (red: WHO grade II, n=112; blue: WHO grade III, n=32 (Log-rang: p=0.1243).

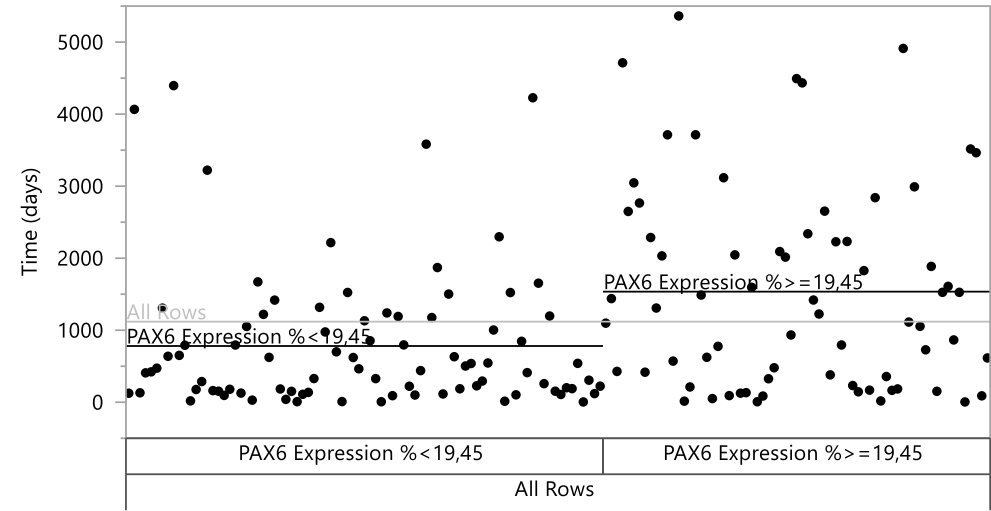

Figure 3: Classification and Regression Tree (CART) analysis for PAX6 expression and survival (time in days) as variable (left: PAX6 <19.45, n=76, mean: 718 days; right: PAX6 >=19.45, n=68, mean: 1603 days

